Dispatch

Inguinal Mass: An Unusual Presentation of Gastroesophageal Junction Adenocarcinoma

Gourav Kaushal, Santhosh Anand, Kalayarasan Raja, Sandip Chandrasekar, Biju Pottakkat, Senthil Gnanasekaran

Department of Surgical Gastroenterology, Jawaharlal Institute of Postgraduate Medical Education and Research, Puducherry, India

Abstract

Gastroesophageal junction (GEJ) tumors are inherently aggressive owing to their location near vital structures and early lymphatic spread. The usual symptoms at presentation are dysphagia, regurgitation, and weight loss. Lymphatic involvement is seen early due to abundant submucosal lymphatics and is an important prognostic marker. Nodal involvement is frequently seen in the mediastinum and abdomen as these are the loco-regional nodal basins. Nodal spread beyond these basins is infrequent. We report a case of GEJ adenocarcinoma with inguinal mass secondary to inguinal nodal metastasis as a presenting symptom.

Keywords: Gastroesophageal junction cancer, gastroesophageal junction tumor, inguinal metastasis, nodal metastasis, unusual metastasis

NTRODUCTION

Gastroesophageal junction (GEJ) cancer refers to tumors that have their epicenter within 5 cm proximal and distal to the anatomic GEJ.[1] Currently, as per the American Joint Committee on Cancer (7th edition), these tumors are grouped under esophageal cancers provided the anatomic GEJ is involved. [2] GEJ cancers are known for their propensity for early nodal involvement due to abundant lymphatic plexus in the gastroesophageal region. Regional nodes are often involved at the time of diagnosis in the majority of patients with GEJ cancer except in those with early-stage tumor. In advanced GEJ cancer, tumor spread may involve nodal groups further away from the tumor. Cervical nodes are the most often involved nonregional nodes in GEJ cancers and point toward incurability and a grim prognosis. Rarely, due to overwhelming lymphatic involvement, afferent lymphatic pathways may get blocked and tumor cells may find unusual routes for metastasis. Although inguinal metastasis from upper digestive tract has been reported previously, it is rarely encountered as the presenting symptom.^[3,4]

CASE REPORT

A 58-year-old man presented with left inguinal swelling of 1-month duration. He did not have dysphagia, gastrointestinal

Access this article online

Quick Response Code:

Website:
www.ijamhrjournal.org

DOI:
10.4103/IJAMR.IJAMR_54_17

bleeding, alteration in bowel habits, jaundice, or respiratory symptoms. Clinical examination revealed a hard left inguinal node mass of size 5 cm × 4 cm [Figure 1]. Besides, he had a hard left supraclavicular node of size 1.5 cm × 1.5 cm. Rest of the systemic examination was unremarkable. Fine-needle aspiration cytology done from the cervical and inguinal node was suggestive of metastatic mucin secreting adenocarcinoma [Figures 2b-d].

To identify the primary tumor, an upper gastrointestinal endoscopy was done that revealed an ulceroproliferative growth involving GEJ. Biopsy from the growth was suggestive of mucin-secreting adenocarcinoma [Figure 2a]. Contrast-enhanced computed tomography of the neck, thorax, and abdomen revealed heterogeneously enhancing growth involving GEJ and proximal stomach along with multiple enlarged lymph nodes in neck, mediastinum, perigastric, para-aortic, and inguinal regions [Figures 3a-d]. Rest of the gastrointestinal tract, solid organs, and lungs were normal. In

Address for correspondence: Dr. Kalayarasan Raja,
Department of Surgical Gastroenterology, Room No 551,
Fourth Floor, Superspeciality Block, JIPMER, Puducherry - 605 006, India.
E-mail: kalayarasanraja@yahoo.com

This is an open access article distributed under the terms of the Creative Commons Attribution-NonCommercial-ShareAlike 3.0 License, which allows others to remix, tweak, and build upon the work non-commercially, as long as the author is credited and the new creations are licensed under the identical terms.

For reprints contact: reprints@medknow.com

How to cite this article: Kaushal G, Anand S, Raja K, Chandrasekar S, Pottakkat B, Gnanasekaran S. Inguinal mass: An unusual presentation of gastroesophageal junction adenocarcinoma. Int J Adv Med Health Res 2017:4:85-7

Received: 17-09-2017, Accepted: 09-11-2017

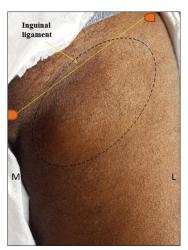

Figure 1: Clinical photograph showing left inguinal mass (black dotted circle)

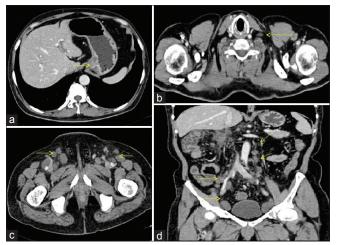

Figure 3: Contrast-enhanced computed tomography abdomen: (a) Axial cuts at the level of gastroesophageal junction showing heterogeneously enhancing wall thickening; (b) Axial cut of neck showing enlarged left supraclavicular lymph node; (c) Axial cut at the inguinal region showing bilateral multiple enlarged nodes; (d) Coronal reconstruction showing multiple enlarged paraaortic, iliac, and pelvic lymph nodes

view of metastatic GEJ tumor, the patient received palliative chemotherapy.

DISCUSSION

Inguinal nodal metastasis from GEJ cancer is rare and has not been reported till date. There have been a few reports of inguinal metastasis from gastric cancer. [3,4] Probable mechanism for inguinal lymph node metastasis in both GEJ and gastric cancer appears to be same. The proposed hypothesis for this occurrence is extensive tumor infiltration of loco-regional lymphatics leading to their blockage and subsequent retrograde flow through paraaortic nodes to inguinal nodes. [5] In the present report, the patient had both supraclavicular and inguinal node metastasis. Extensive tumor infiltration of cisterna chyli would have resulted in blockage of the thoracic duct with a subsequent retrograde

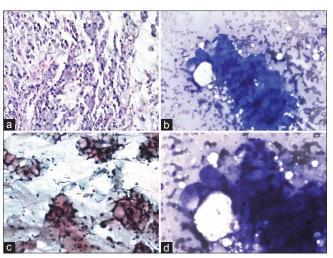

Figure 2: (a) Biopsy from the gastroesophageal junction growth shows mucin secreting adenocarcinoma (H and E, \times 40); (b and c) Fine needle aspiration cytology from inguinal lymph node shows clusters of tumor cells with intracytoplasmic mucin (Giemsa and Pap, \times 100); (d) Fine needle aspiration cytology from cervical lymph node shows similar cytomorphology (Giemsa, \times 400)

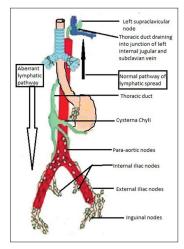

Figure 4: Schematic diagram depicting normal upward lymphatic flow (solid arrow) and downward aberrant lymphatic flow secondary to tumor infiltration and blockade of normal pathway

flow [Figure 4]. The above mechanism is supported by the conspicuous paraaortic involvement in the present case. Inguinal nodal metastasis is equivalent to distant spread in GEJ cancer and carries a poor prognosis. Hence, the patient was referred for palliative chemotherapy. The unique findings of the present report are the presence of both inguinal and supraclavicular lymph node metastases and the initial presentation of the GEJ cancer with inguinal lymph node metastasis.

CONCLUSION

Metastases to inguinal nodes may be secondary to the tumor at distant sites. Whenever local cause for nodal involvement is not found, upper gastrointestinal tract should be screened, as the retrograde lymphatic spread is a possibility. Kaushal, et al.: Inguinal node metastasis from GE junction adenocarcinoma

Declaration of patient consent

The authors certify that they have obtained all appropriate patient consent forms.

Financial support and sponsorship

Nil

Conflicts of interest

There are no conflicts of interest.

REFERENCES

1. Siewert JR, Stein HJ. Carcinoma of the gastroesophageal

- junction-classification, pathology and extent of resection. Dis Esophagus 1996;9:173-82.
- Edge SB, Byrd DR, Compton CC, Fritz AG, Greene FL, Trotti A, editors. AJCC cancer staging manual (7th ed). New York, NY: Springer; 2010
- Prabhu PR, Cherian JV, Varghese SJ, Gunaseelan KR, Murali A, Jayanthi V. Inguinal metastasis in gastric cancer-a path less trodden. Gastrointest Cancer Res 2008;2:102-3.
- Lügering N, Menzel J, Westermann G, Domschke W. Signet ring cell carcinoma of the stomach – A case of diagnostic dilemma. Z Gastroenterol 2000;38:177-80.
- Imachi M, Tsukamoto N, Amagase H, Shigematsu T, Amada S, Nakano H, et al. Metastatic adenocarcinoma to the uterine cervix from gastric cancer. A clinicopathologic analysis of 16 cases. Cancer 1993;71:3472-7.